CASE STUDY #2

A 91 year-old female; HTN, COPD, dementia; bedfast

Patient is a new admission who presented with multiple pressure wounds.

6/9/2009

Site #1: Right Trochanter: Stage IV 4.8 x 3.0 x 0.6 About 75% necrotic tissue, 25% granulation tissue Dress with Santyl and gauze QD

Site #2: Right Iliac: Stage IV 6.4 x 3.2 x 0.4 About 50% necrotic tissue, 50% granulation tissue Dress with Santyl and gauze QD

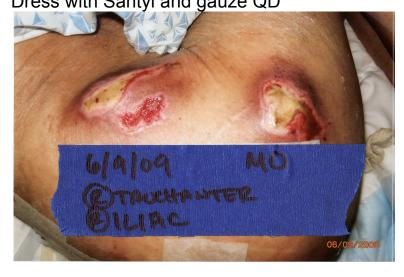

7/23/2009

Site #1: Right Trochanter: Stage IV 4.2 x 3.4 x 0.7 About 25% necrotic tissue, 75% granulation tissue Dress with Santyl and gauze QD

Site #2: Right Iliac: Stage III 1.5 x 0.5 x 0.2 About 25% yellow slough, 75% granulation tissue

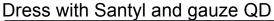

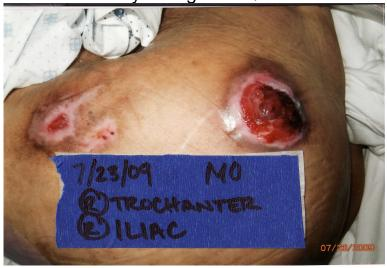

2/11/2010

Site #1: Right Trochanter: Stage IV 0.8 x 0.5 x 0.5 About 5% yellow slough, 95% granulation tissue Dress with Santyl and gauze QD

Site #2: Right Iliac: HEALED

Dress with Vitamin A & D and gauze QD

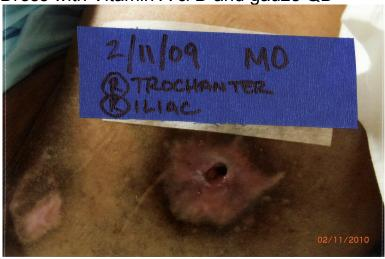

*photo should be dated 2/11/2010